2019 Image of the Year

HONORABLE MENTION



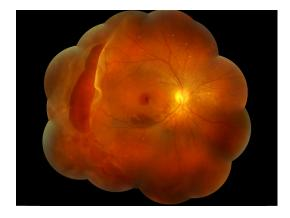

PRESENTED TO

Somnath Chakraborty, MD

Retina Institute of Bengal, Siliguri

IMAGE TITLE

Multiple Retinal Lesions Secondary to Blunt Trauma Image number 28290

> Suber S. Huang, MD, MBA, ASRS Retina Image Bank Curator

Suber 5 Huang

